

Colour Doppler Evaluation of Extracranial Carotid Artery in Patients Presenting with Acute Ischemic Stroke and Correlation with Various Risk Factors

SAMRIN HAQ¹, MANOJ MATHUR², JASVIR SINGH³, NAVKIRAN KAUR⁴, RAMINDERPAL SINGH SIBIA⁵, RAJESH BADHAN⁶

ABSTRACT

Introduction: Stroke is defined as an abrupt onset of neurologic deficit due to vascular cause. It is one of the leading causes of mortality and morbidity all over the world making early diagnosis and treatment inevitable. Lesions of extra cranial carotid arteries are implicated in majority of cases of acute ischemic stroke. Carotid Doppler is a non-invasive imaging technique, with sensitivity approaching that of angiography. Computed Tomography (CT) plays a major role to assess the site and nature of the lesion in patients with acute ischemic stroke.

Aim: To evaluate the role of carotid Doppler sonography in patients presenting with acute ischemic stroke and find association between carotid artery stenosis and risk factors such as diabetes mellitus, hypertension, hyperlipidemia, smoking and age.

Materials and Methods: The present study was conducted on 50 patients. CT scan was done to diagnose acute ischemic stroke in patients who presented to emergency medicine with symptoms of acute ischemic stroke. Retrospectively CIMT and plaque characterization were done by gray scale ultrasound. Site and severity of stenosis were assessed on colour Doppler. All these findings were correlated with clinical presentation and risk factors. The collected data was statistically analyzed and multivariant logistic regression (R-value) test of significance was applied by using SPSS 16.0 version software.

Results: On carotid Doppler, ICA/CCA PSV ratio was good predictor of stenosis and ratio above three indicates significant stenosis (>60%). Carotid bulb was most common location of plaque formation. Hypertension and diabetes were the most prevalent risk factors for cerebral ischemic stroke. Out of total 50 patients, 32 had hypertension (64%) and 22 had diabetes (44%). Hypertension and hyperlipidemia showed maximum mean R-values (0.275 and 0.048 respectively) and positive correlation with stenosis and increased CIMT in acute ischemic stroke patients.

Conclusion: The present study highlights the importance of Doppler sonography in acute ischemic stroke patients through surveillance of atherosclerosis.

INTRODUCTION

Stroke is defined as a sudden onset of focal neurological deficit lasting for more than 24 hours with no apparent cause other than vascular origin. The 24 hours threshold in the definition excludes Transient Ischemic Attacks (TIA) [1]. Stroke is classified depending upon its aetiology into either ischemic stroke (85%) or haemorrhagic stroke (15%) [1,2] about 80% of strokes are thromboembolic in origin and the embolus arises from the carotid plaque [3]. Early detection of the atheromatous changes in the carotid artery will reduce the stroke related morbidity and mortality. Sonographic evaluation of the carotid arteries, are used for risk assessment; on gray scale, CIMT in common carotid artery is evaluated on gray scale ultrasound [4]. The plaques are characterized as echogenic, calcified or hypoechoic or associated with intraplaque haemorrhage and surface ulceration and percentage stenosis [5]. The North American Symptomatic Carotid Endarterectomy Trial (NASCET) and European Carotid Surgery Trialists (ECST) collaborative group showed a benefit of carotid endarterectomy for recently symptomatic patients with internal carotid lumen diameter narrowing of 70% or more [6]. In the present study, all patients with neurologic deficits underwent Non-Contrast Computed Tomography (NCCT) brain and diagnosis of acute ischemic stroke was made. Then retrospectively patients were evaluated by the carotid doppler sonography to find out the prevalence of carotid artery stenosis in acute ischemic stroke patients. Association between carotid artery stenosis and various

Keywords: Atherosclerosis, Computed Tomography scan, Stenosis

risk factors such as diabetes mellitus, hypertension, hyperlipidemia, smoking and age was determined by taking detailed clinical history, laboratory investigations and examination of the patients.

MATERIALS AND METHODS

The present study was a hospital based prospective study conducted in Rajindra Hospital Patiala, Punjab, India, in patients who presented with clinical symptoms of acute ischemic stroke. The study was conducted on 50 patients over a period of three years from 2010-2013. Institutional review board approval for conducting this study was obtained and informed consent of study patients was taken. Patients in which the duration of stroke was less than one week, head injury and haemorrhagic stroke patients were excluded from the study. Detailed clinical history was taken from each patient. This included- age, sex and risk factors such as hypertension, diabetes mellitus, hyperlipidemia (Serum cholesterol, triglyceride levels), and smoking. The study required the lipid profile, CT scan brain, carotid doppler, blood pressure, post-prandial blood sugar and fasting blood sugar. CT scan was performed with Siemens-Somatom Emotion 6 slice third generation spiral CT. Doppler sonography was performed with Philips Envisor ultrasound machine and Philips HD 11E 3D and 4D machine with 7.5 Mhz linear array transducer. All patients' detail including serum lipid profile, blood sugar level and blood pressure were obtained from their admission file records.

Carotid Colour Doppler Examination Technique

Carotid arteries were examined with patient in the supine position. Neck exposure was enhanced by tilting and rotating the head away from the side being examined, and ipsilateral shoulder being dropped as far as possible. The examiner was seated at the right side of the patient. The posterolateral and far posterolateral transducer positions were used to examine the carotid arteries in long axis (longitudinal). Short axis (transverse) views of the carotid arteries were obtained from an anterior, lateral or posterolateral approach. All the examinations were performed by the same operator with a Doppler angle of 60°.

On gray scale, presence or absence of plaque, location of plaque and plaque characteristics such as echo pattern, calcification, any ulceration or intra-plaque haemorrhage were evaluated.

On Doppler study, PSV and EDV of CCA, ICA and ECA were evaluated. Criteria used for measuring percentage of stenosis in our study: (a) ICA/CCA PSV ratios; and (b) Residual lumen diameter at most stenotic portion.

STATISTICAL ANALYSIS

The collected data was statistically analysed and R-value test of significance was applied by using SPSS 16.0 version software.

RESULTS

In present study, out of 50 patients, 30 (60%) patients were males and 20 (40%) were females. Out of the 50 patients studied, 28 patients had ischemic stroke on right side and 21 had ischemic stroke on left side. One had bilateral involvement. On right side, 13 patients had anterior circulation infarct, 11 patients had posterior circulation infarct and four had watershed zone involvement. On the left side, 11 patients had anterior and five had posterior circulation stroke and five patients had watershed zone infarct. MCA territory was most commonly involved in anterior circulation stroke [Table/ Fig-1]. Out of 21 MCA stroke patients, 10 had right-sided and 11 had left-sided stroke [Table/Fig-2].

A total of 31 patients had extracranial carotid artery stenosis, out of which 19 were males and 12 were females. Maximum number of patients who had stenosis belonged to 51-60 years of age group. Twenty patients had <50% stenosis. Seven had 50-69% stenosis.

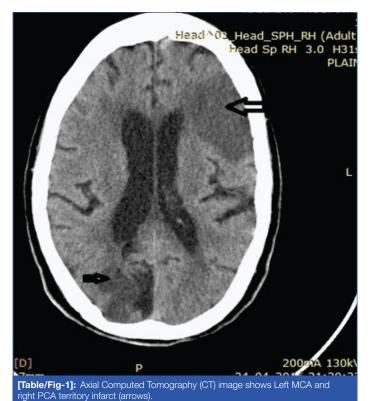

Three had \geq 70% stenosis [Table/Fig-3,4]. One had complete occlusion. Nine patients had significant stenosis >60% [Table/Fig-5,6].

CIMT in present study was higher in males as compared to females and this difference was statistically significant (p-value <0.05). Most common location of plaque was carotid bulb [Table/Fig-7]. A total of 19 plaques were noted in carotid bulb region out of 49 total plaques (38.7%). Next most common location was CCA itself. Least common location was ECA. Out of total 49 plaques, 29 plaques were present on right side and 20 plaques on left side. Echogenic plaques were most commonly noted on both sides [Table/Fig-8] and ultrasound picture showing echogenic thrombus in [Table/Fig-9]. No intraplaque haemorrhage/ulceration seen in the present study.

Hypertension and diabetes were the most prevalent risk factors for cerebral ischemic stroke. Out of total 50 patients, 32 had hypertension (64%) and 22 had diabetes (44%).

R-value of statistical significance was applied. R-value signified positive correlation between various risk factors, CIMT and percentage stenosis. Hypertension was the most common risk factor associated with stenosis and increased CIMT [Table/Fig-10], second most common risk factor was hyperlipidemia (both of these showed positive correlation with stenosis and increased CIMT) [Table/Fig-11].

CT Findings	No. of Patients	Percentage
Right MCA	10	20.0
Right ACA	02	4.0
Right AICA	01	2.0
Right PCA	07	14.0
Right PICA	04	8.0
left MCA	11	22.0
Left PCA	02	4.0
Left PICA	03	6.0
Left MCA/ACA	2	4.0
Right MCA/ACA	1	2.0
Right MCA/PCA	3	6.0
Left MCA/PCA	3	6.0
Right MCA Left PCA	1	2.0
Total	50	100.0

[Table/Fig-2]: CT scan findings in stroke patients.

MCA-middle carotid artery, ACA-anterior cerebral artery, PCA-posterior cerebral artery, PICA-posterior inferior cerebral artery, AICA-anterior inferior cerebral artery

Age Group (in years)		Stenosis %				Complete
	Gender	Normal	Mild <50%	Moderate 50-69 %	Severe ≥70 %	occlusion
31-40	Male	0	0	0	0	0
	Female	0	1	0	0	0
41-50	Male	5	1	0	0	0
	Female	0	1	0	0	0
51-60	Male	4	6	0	0	0
	Female	3	1	3	0	0
61-70	Male	4	2	2	0	1
	Female	1	2	1	1	0
71-80	Male	2	2	0	1	0
	Female	0	2	0	0	0
81-90	Male	0	2	1	1	0
	Female	0	0	0	0	0
Tota		19	20	7	3	1

[Table/Fig-3]: Distribution of patients with maximum stenosis with age and sex

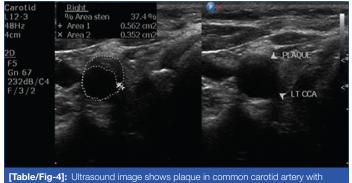

area of stenosis being 37.4%

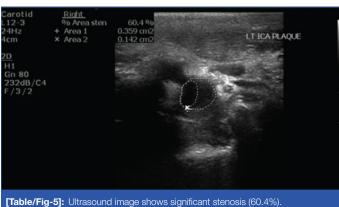

Stenosis	Right side	Left side	Bilateral stenosis		
<60%	17	10	-		
>60%	5	02	2		
Total 22 12 02					
[Table/Fig-6]: Percentage of significant stenosis.					

Plaque Location	Number of plaques	Percentage	
Common Carotid Artery (CCA)	15	30.6	
Carotid Bulb	19	38.7	
Common Carotid Artery Bifurcation	5	10.2	
Internal Carotid Artery (ICA)	9	18.3	
External Carotid Artery (ECA)	1	2	
Total	49	100	
[Table/Fig-7]: Plaque location.			

Plaque	Right		Left	
Characterisation	No. of Patients	Percentage	No. of Patients	Percentage
Hypoechoic	09	31.0	05	25.0
Echogenic calcified	04	13.7	04	20.0
Echogenic	16	55.2	11	55.0
Total	29	100	20	100
Table (Fig. 0). Discuss characteristics				

[Table/Fig-8]: Plaque characterisation

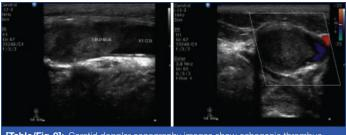

[Table/Fig-9]: Carotid doppler sonography images show echogenic thrombus in a common carotid artery completely occluding its lumen.

Risk Factors	Total patients having specified risk factors	Patients having stenosis (percentage)	CIMT ≥ 0.09	R-value (Multiple Logistic Regression)
Hypertension	32	25	22	0.275
Hyperlipidemia	10	6	6	0.048
Diabetes	22	13	4	0.034
Smoking	14	7	6	0.028
[Table/Fig-10]:	[Table/Fig-10]: Association of risk factors with CIMT and stenosis.			

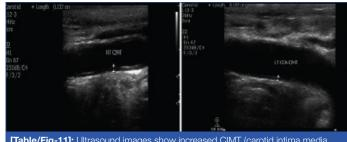

[Table/Fig-11]: Ultrasound images show increased CIMT (carotid intima media thickness) on both sides.

Study	Gender	Systolic blood pressure (mm Hg)		
Philip A et al., [10]	Males Females	139.3 mmHg 142.8 mmHg		
Present study	Males Females	144.58 mmHg 157.25 mmHg		
Table/Fig-121: 0	[Table/Fig-12]: Comparison of mean Systolic Blood Pressure (SBP) of present			

study with previous study.

Study	Mean CIMT males	Mean CIMT females
Vicenzini E et al., [18]	Right (R) 0.98±0. 18 Left (L)1.02±0.21	R 0.90±0.18 L 0.92±0.19
Riccio SA et al., [19]	Overall 0.88±0. 15	Overall 0.84±.20
Present study (2014)	R 0.097333 L 0.089666 Overall 0.091±0.021	R 0.0835 L 0.082 Overall 0.082±0.020

viou<u>s studi</u>e [Table/Fig-13]: Comparison of CIMT of pr stud

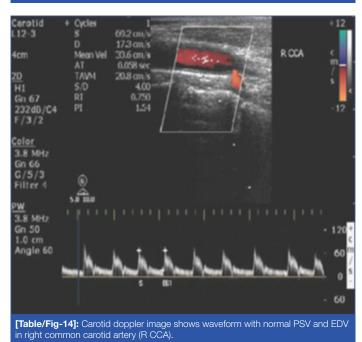

DISCUSSION **Distribution of Stroke**

In present study, 28 patients had ischemic stroke on right side and 21 had ischemic stroke on left side. One had bilateral involvement. Anterior circulation infarct was more common than posterior circulation infarct. MCA territory stroke was the most prevalent [Table/Fig-2]. This result was different from the study conducted by

Baidya OP et al., in which imaging findings showed that majority of the patients (52%) had left side lesion in brain and anterior circulation was the most common territory involved in the brain [7].

Ischemic Stroke and Risk Factor Association

Age: The incidence of stroke increases after 60 years of age according to previous studies [8]. Most patients belonged to 51-60 years of age group (34%), in which 10 were males and seven were females. Next most common age group was 61-70 years (28%) in which nine were males and five were females. Iemolo F et al., in his study showed that only 2.5% of stroke victims were females [9]. In present study, 30 (60%) patients were males and 20 (40%) were females.

Hypertension: Hypertension was most prevalent risk factor (64%) seen in present study. Atherosclerosis in hypertension results from the continuous trauma to the endothelium and ultimately leads to the plaque formation and contributes to plaque growth [9]. [Table/ Fig-12] shows that mean systolic blood pressure in females was more as compared to males and these results were comparable with study done by Philip A et al., [10].

Garg S et al., demonstrate the association of risk factors with wall thickness and stenosis by using multiple regression analysis. In this study, risk factors such as diabetes, smoking, hyperlipidemia and cardiac disease showed maximum mean values. Smoking and heart disease showed maximum positive correlation with stenosis [11]. In present study, hypertension and hyperlipidemia showed maximum mean values and positive correlation with stenosis.

Diabetes mellitus: It is recognized significant risk factor. Plasminogen activator antigen and plasminogen activator inhibitor-1 levels have been significantly associated with ischemic stroke in diabetic patients [12]. In present study, 22 patients were diabetic (36.66%) out of 50 acute ischemic stroke patients. Out of 22 diabetic patients, nine were normal, 8 (44%) patients had <40% stenosis, 4 (18.18%) patients had >40% stenosis and one had complete occlusion (4.5%). This result was comparable with study done by Sethi SK et al., in which out of total 16 diabetics patients, five were normal [13]. Eight had <40% stenosis, two had >40% stenosis and one had complete occlusion [13].

Cigarette smoking: Chronic cigarette smoking is a strong predictor for severe extracranial carotid atherosclerosis [14]. In present study, smoking was the least common factor associated with increased CIMT and stenosis, may be due to the fact that the study was conducted in Punjab and prevalence of smoking in Punjab is less (3%) as compared to other states [15].

Ischemic Stroke and Carotid Parameters

Carotid Intima Media Thickness (CIMT): CIMT is related to adaptive hypertrophy of the media layer and not a true representation of an atherosclerotic lesion [16]. Increased CIMT may be represented by "fatty streaks" composed of foamy macrophages which have a non-raised appearance in the arterial lumen. In contrast, "pathologic intimal thickening" is increased CIMT, which represents the earliest manifestation of progressive atherosclerosis [17]. In present study, 0.09 cm was taken as a cut-off value for increased CIMT.

In present study, mean CIMT in males 0.091±0.021 and in females 0.082±0.020 [Table/Fig-13]. This difference in CIMT was statistically significant (p-value<0.05) [18,19].

Plaque: Atherosclerotic disease involves extracranial carotid arteries usually within 2 cm of the carotid bifurcation in approximately 30-60% patients [6]. Carotid sonography is unique among vascular imaging procedures in that it can assess plaque location and composition. Plaque features marked by carotid Doppler may be useful for selection of medical and surgical therapy [8]. Most common site of plaque in present study was carotid bulb (38.7%) [Table/ Fig-7]. Plaques seen on ultrasonography of carotids were classified in many different ways in the previously done studies. In present

study, we took into consideration the location and morphology of the plaque along with its characteristics. Plaque characteristics such as echogenic, hypoechoic or calcified and whether ulcerated or smooth or any intraplaque haemorrhage were studied. Most of the plaques in present study were echogenic and smooth. No surface ulceration/intraplaque haemorrhage was seen in any of them. Intraplaque haemorrhages in the carotid plaques lead to frank ulceration and severe luminal narrowing due to rapid progression [6]. Consistent with the study done by Sethi SK et al., and Petrovic S et al., the most common location for plaque formation is the carotid bulb [13,20]. This is due to the fact that there is a sudden and rapid change in the velocity and direction of blood in the bulb region leading to increase in stress faced by the arterial walls and thus, having higher propensity to get damaged [21].

Carotid Stenosis

Two methods were used in two large population based studies that were done to quantify the carotid stenosis using catheter angiography (the gold standard). One of these two studies was the NASCET which used the criterion of diameter reduction and the other one was ECST [6]. The measurement of carotid stenosis in the present study was done using the method of percentage area reduction [6,20]. Normal CCA Doppler waveform is shown in [Table/ Fig-14]. In the previous literature, different authors observed that one of the three major Doppler parameters that is, PSV, EDV, or PSV ratio is the most accurate predictor of clinically significant ICA stenosis [6]. As the ratio compensates from patient to patient physiological variability and also compensate for instrument variability, PSV ratio has been considered best for assessing stenosis. NASCET demonstrated that the long-term benefits of endarterectomy were significantly greater than medical treatment in patients with 60% or 70% ICA stenosis, whether symptomatic, or asymptomatic. Also, the endarterectomy trials established 60-70% diameter reduction as clinically significant levels of ICA stenosis. ICA/CCA, PSV ratio of >1.8 is an indicator of 60% or greater and a ratio of 3.7 is an indicator of more than 80% diameter stenosis. If PSV ratio >1.5 is an indicator of 50% or greater stenosis. It has been found that the ratio is more accurate than PSV [6]. In present study, ICA/CCA PSV ratio of >1 was indicative of <50% stenosis, ratio >2 indicative of 50-69% stenosis and ratio >3 is indicative of >70% stenosis. By using this criteria of ICA/CCA ratio, out of 50 patients, 20 patients had <50% stenosis. Seven had 50-69% stenosis. Three had \geq 70 % stenosis. One had complete occlusion. Nine patients had significant stenosis >60%.

In view of the above mentioned findings, the role of carotid sonography in detecting the site and morphology of plaque and quantifying the degree of stenosis is well justified especially in high risk patients. Most patients in present study belonged to 51-60 years of age group. Hence, patients aged above 50 years with the risk factors mentioned in the study should undergo screening of extracranial carotid arterial system by duplex sonography.

LIMITATION

Some patients of acute ischemic stroke presented in debilitated and unconscious states which resulted in difficult patient's positioning during carotid doppler examination. Large calcified plaques obscured the area of examination due to posterior acoustic shadowing. In patients with high carotid bifurcation, external and internal carotid arteries could not be evaluated properly.

CONCLUSION

In the present study, anterior circulation stroke was more common than posterior circulation stroke with MCA territory being the most prevalent site of ischemic stroke. Hypertension and diabetes were most prevalent risk factors for stroke. Hypertension and hyperlipidemia showed maximum mean R-values and positive correlation with stenosis and increased CIMT. Smoking was the least common factor associated. Most common site of plaque was carotid bulb. Echogenic plaques were most commonly noted on both sides. Doppler sonography is a safe, non-invasive, accurate and less time consuming method of diagnosing carotid stenosis. The present study highlights the importance of doppler sonography in stroke patients through surveillance of various risk factors that predisposes a person to cerebral ischemia. In future routine screening of high risk patients is necessary to prevent the occurrence of stroke.

ABBREVIATION

CIMT- Carotid Intima Media Thickness

PSV- Peak Systolic Velocity

EDV-End Diastolic Velocity

CCA-Common Carotid Artery

ICA-Internal Carotid Artery

ECA-External Carotid Artery

MCA-Middle Carotid Artery

ACA- Anterior Cerebral Artery

PCA-Posterior Cerebral Artery

PICA-Posterior Inferior Cerebral Artery

AICA-Anterior Inferior Cerebral Artery

NASCET-North American Symptomatic

Carotid Endarterectomy Trial

ECST-European Carotid Surgery Trialists.

REFERENCES

- Smith WS, English JD, Johnston SC. Cerebrovascular Diseases. In: Longo DL, [1] Fauci AS, Kasper DL, Hauser SL, Jameson JL, Loscalzo J(eds). Harrisons's Principles of Internal Medicine (18th edn.) McGraw-Hill 2012;3271-78.
- [2] Rumack CM, Wilson SR, Charboneau JW, Levine D. The extracranial cerebral vessels In: Diagnostic Ultrasound (4th ed.) Elsevier-Mosby 2010; 948-49.
- Donnan GA, Fisher M, Macleod M, Davis SM. Stroke. [3] Lancet. 2008;371(9624):1612-23.

- [4] Polak JF, O'Leary DH. Intima-media thickness: a tool for atherosclerosis imaging and event prediction. The American Journal of Cardiology. 2002;14:244-69.
- Sitzer M, Müller W, Siebler M, Hort W. Plaque ulceration and lumen thrombus [5] are the main sources of cerebral microemboli in high-grade internal carotid artery stenosis. Am Heart Assoc. 1995;8:456-61.
- Fernandes M, Keerthiraj B, Mahale AR, Kumar A, Dudekula A. Evaluation of [6] carotid arteries in stroke patients using colour Doppler sonography: A prospective study conducted in a tertiary care hospital in South India. Int J Appl Basic Med Res. 2016;6(1):38-44.
- Baidya OP, Tiwari S, Usman K. Acute ischemic stroke in young adults-a hospital based study in North India. International Journal of Biomedical Research. 2015;6(2).
- [8] Park JB, Charbonneau F, Schiffrin EL. Correlation of endothelial function in large and small arteries in human essential hypertension. Journal of Hypertenion. 2001;19:415-20.
- [9] lemolo F, Martiniuk A, Steinman DA, Spence JD. Sex differences in carotid plague and stenosis. Stroke. 2004;35:477-81.
- [10] Philip A. Wolf MD. Stroke Risk Profiles. Stroke. 2009;40(3 Suppl):S73–S74.
- [11] Garg S, Kashikar SV, Phatak S. Colour doppler evaluation of extracranial carotid arteries: a clinical and radiological correlation. Journal of Clinical and Diagnostic Research. 2016;10(1):TC06-TC10.
- [12] Grant PJ. Diabetes mellitus as a prothrombotic condition. Grant PJ J Intern Med. 2007;262(2):157-72.
- [13] Sethi SK, Solanki RS, Gupta H. Colour and duplex Doppler evaluation of extracranial carotid artery in patients presenting with transient ischemic attack and stroke- a clinical and radiological correlation. J Radiol Imag. 2005;15:1:91-98
- [14] O'Donnell MJ, Xavier D, Liu L, Zhang H, Chin SL, Rao-Melacini P, et al. Risk factors for ischaemic and intracerebral haemorrhagic stroke in 22 countries (the INTERSTROKE study): a casecontrol study. Lancet. 2010;376(9735):112-23.
- [15] Jindal SK, Aggarwal AN, Gupta D, Kashyap S, Chaudhary D. Prevalence of tobacco use among school going adolescents in North Indian States. Indian J Chest Dis Allied Sci. 2005;47:161-66.
- [16] Touboul PJ, Hennerici MG, Meairs S, Adams H, Amarenco P, Desvarieux M, et al. Mannheim intima-media thickness consensus. Cerebrovasc Dis. 2004;18(4):346-49.
- [17] Wannarong T, Parraga G, Buchanan D. Progression of carotid plaque volume predicts cardiovascular events. Stroke. 2013;44(7):1859-65.
- [18] Vicenzini E, Ricciardi MC, Puccinelli F, Altieri M, Vanacore N, Piero TD, et al. Common carotid artery intima-media thickness determinants in a population study. J Ultrasound Med. 2007;26:427-32.
- [19] Riccio SA, House AA, Spence JD, Fenster A, Parraga G. Carotid ultrasound phenotypes in vulnerable populations. Cardiovascular Ultrasound. 2006;4:44.
- [20] Petrovic S, Petrovic D, Rancic Z, Zivkovic M, Bojanovic A, Budjevac D. The significance of colour doppler sonography in selection of patients for carotid endarterectomy. Acta Fac Med Naiss. 2006;23(1):31-38.
- [21] Lenzi GL, Vicenzini E. The ruler is dead: an analysis of carotid plaque motion. Cerebrovasc Dis. 2007;23:121-25.

PARTICULARS OF CONTRIBUTORS:

- Junior Resident, Department of Radiology, GMC, Patiala, Punjab, India.
- Associate Professor, Department of Radiology, GMC, Patiala, Punjab, India. 2.
- З. Junior Resident, Department of Radiology, GMC, Patiala, Punjab, India.
- 4. Associate Professor, Department of Medicine, GMC, Patiala, Punjab, India. 5
- Professor and Head, Department of Radiology, GMC, Patiala, Punjab, India. 6. Senior Resident, Department of Radiology, GMC, Patiala, Punjab, India.

NAME, ADDRESS, E-MAIL ID OF THE CORRESPONDING AUTHOR:

Dr. Samrin Haq, Junior Resident, Department of Radiology, GMC, Room no. 204, Patiala-147001, Punjab, India. E-mail: samrinhaq13@gmail.com

FINANCIAL OR OTHER COMPETING INTERESTS: None.

Date of Peer Review: Dec 23, 2016 Date of Acceptance: Jan 18, 2017 Date of Publishing: Mar 01, 2017

Date of Submission: Nov 18, 2016